Brachial Plexus



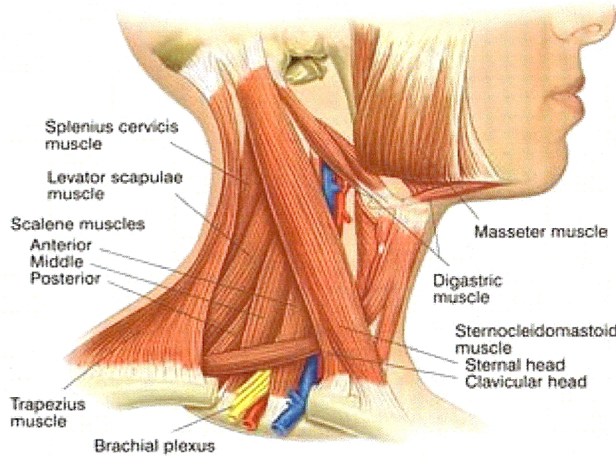

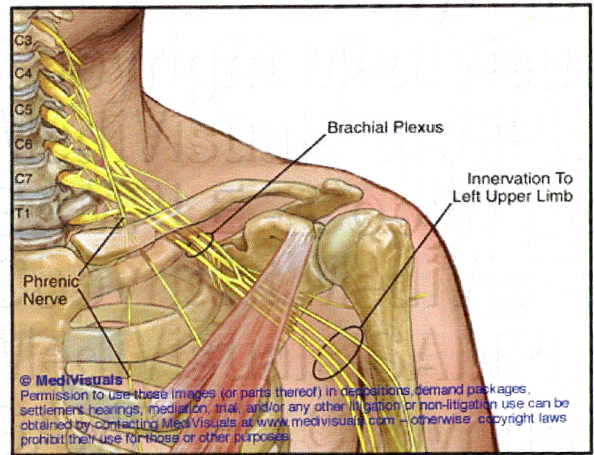

Rotation



Flexion Forward Head Bending

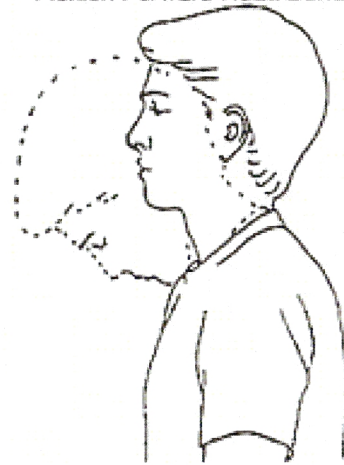

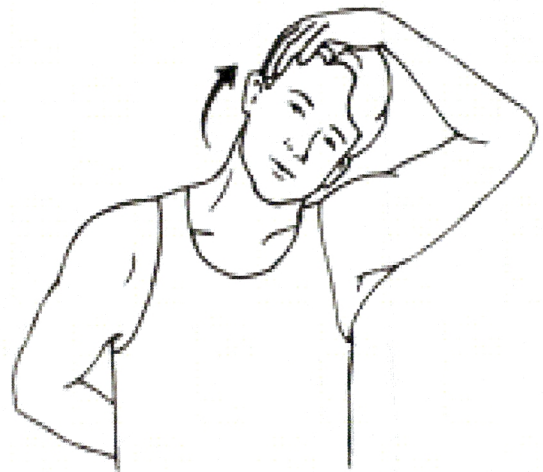

Head Wins

Hand Wins

Head Wins

Hand Wins



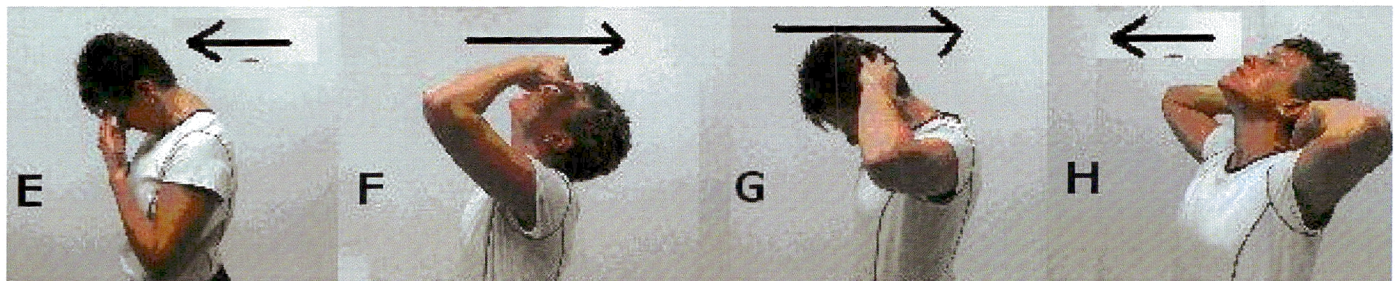

Head Wins

Hand Wins

Head Wins

Hand Wins

THE ARROW REPRESENTS THE DIRECTION THE HEAD IS MOVING & THE HANDS ARE RESISTING, BUT NOT STOPPING, THE MOVEMENT.